CASO CLÍNICO 2

PERIAPICAL PRETRATAMIENTO

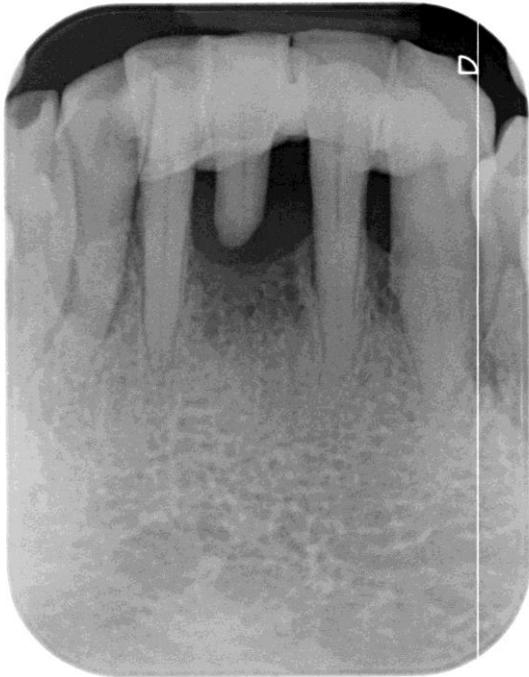

CIRUGÍA

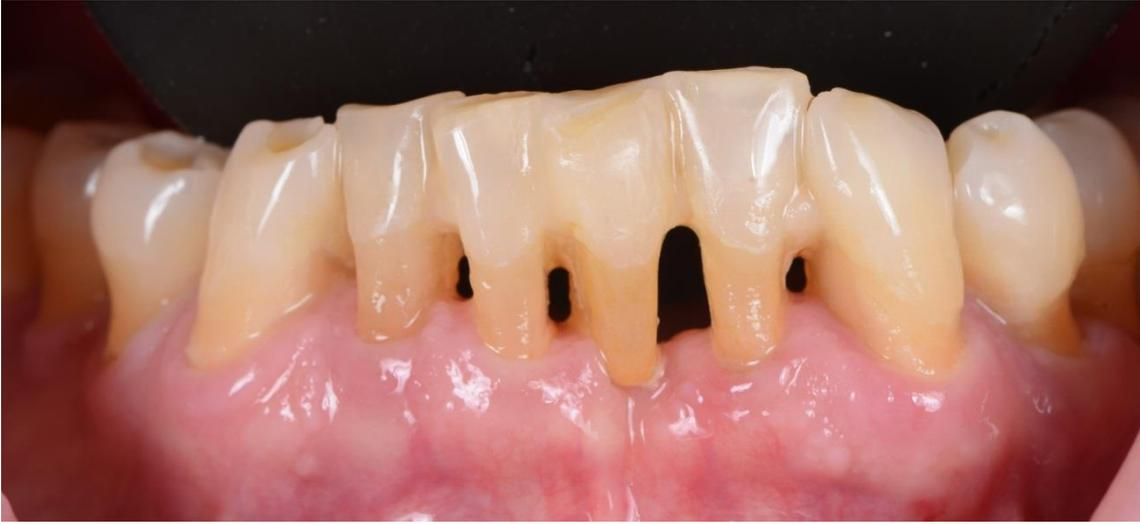

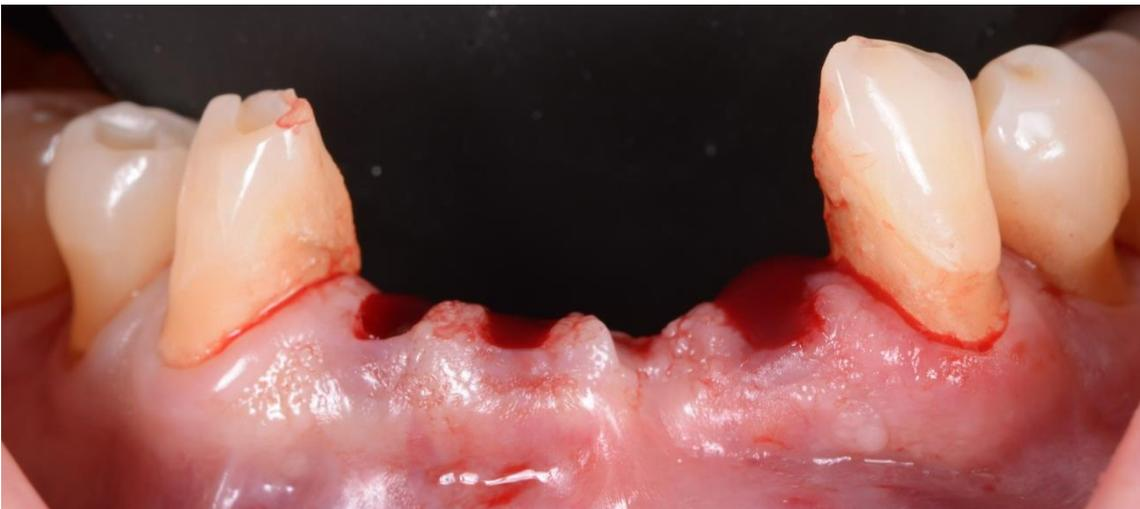

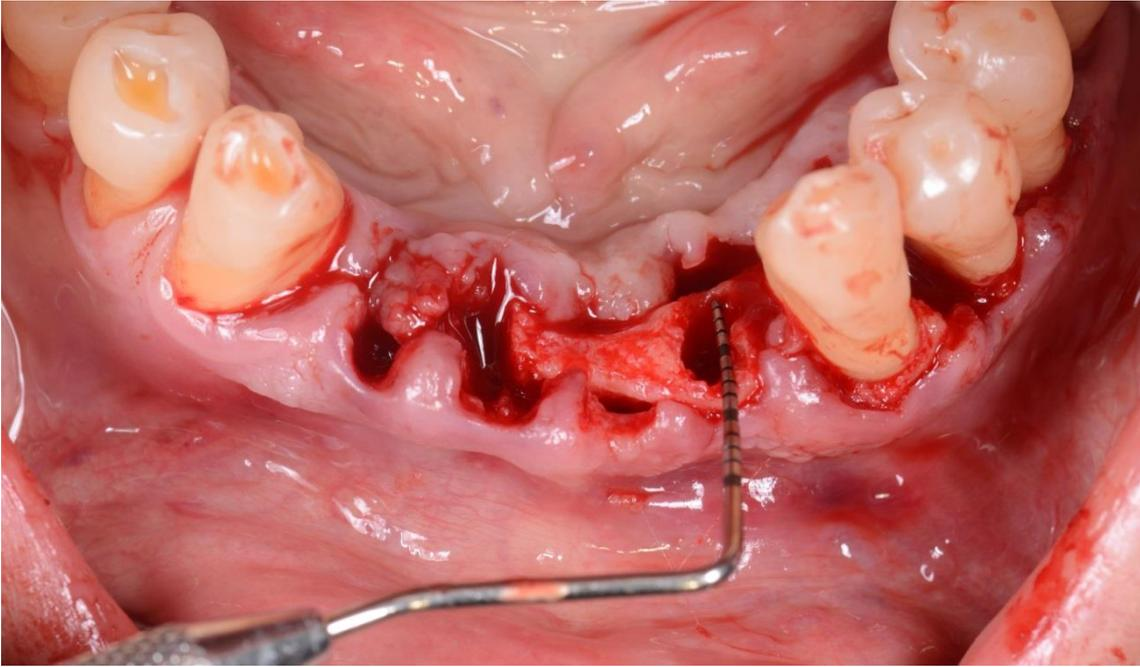

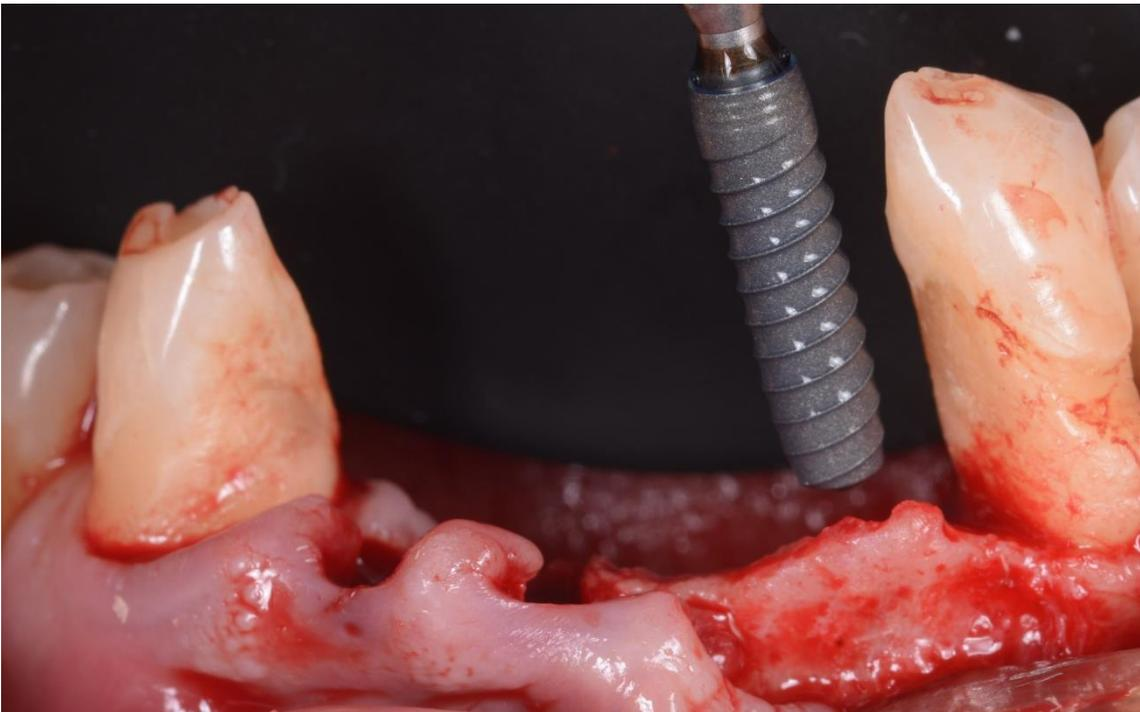

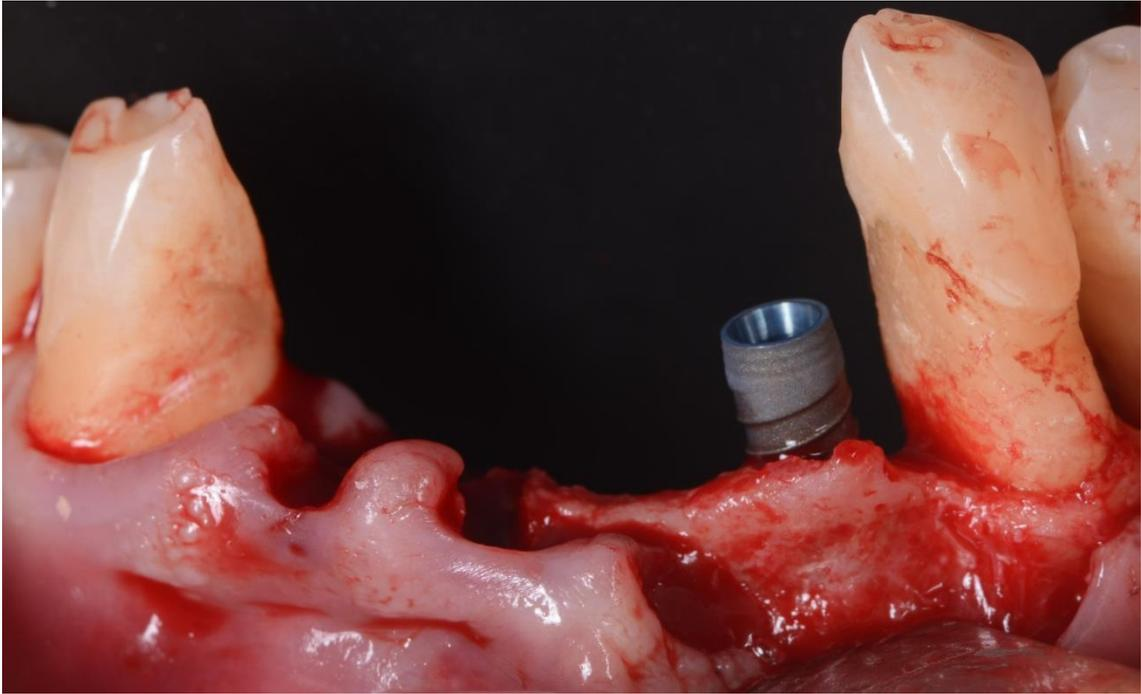

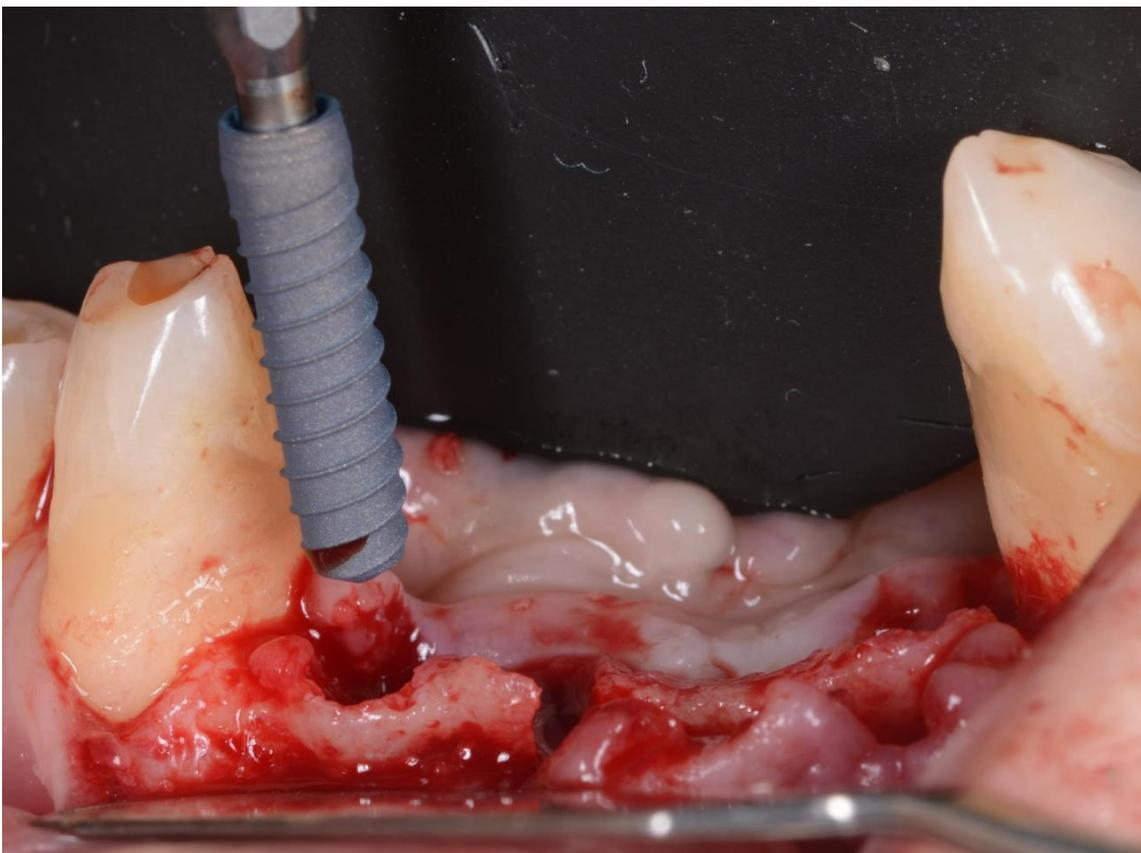

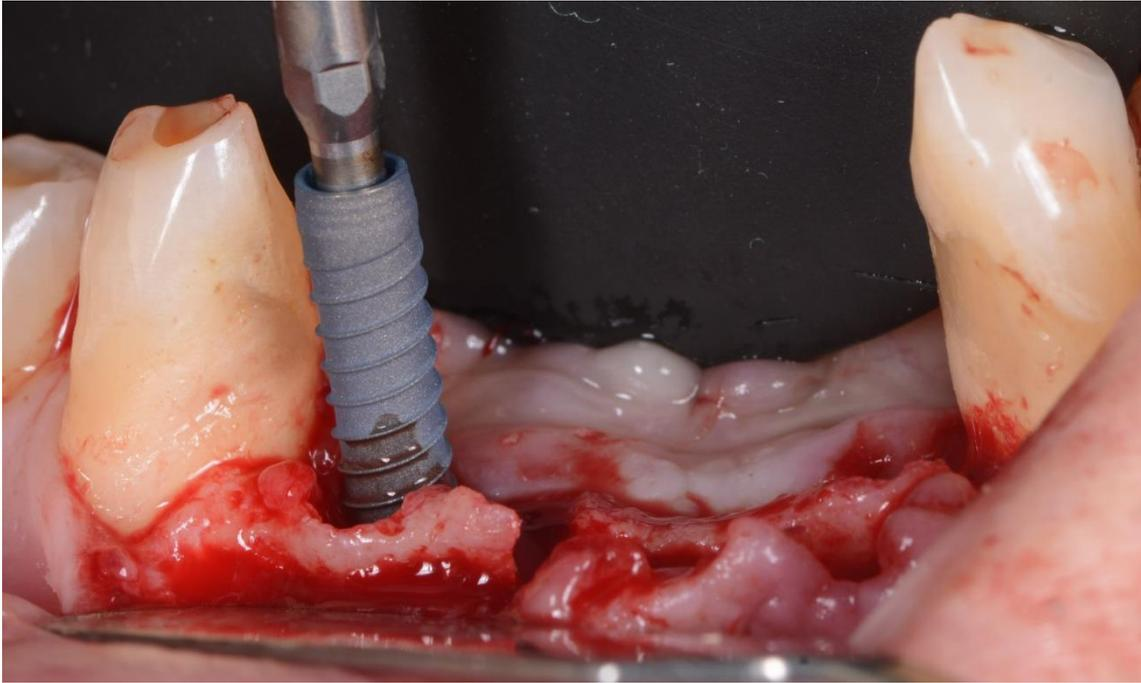

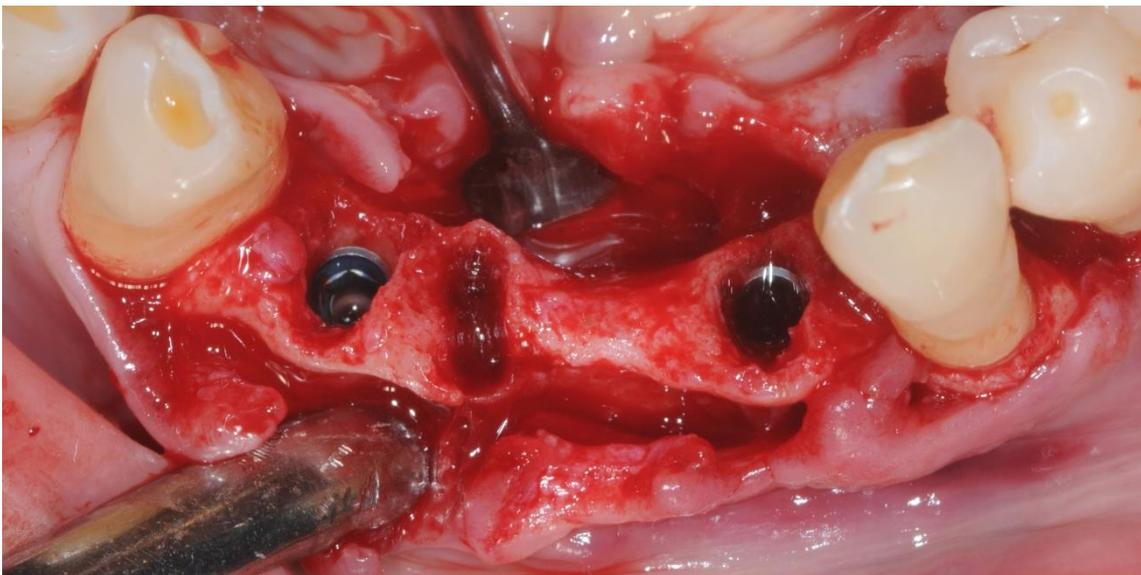

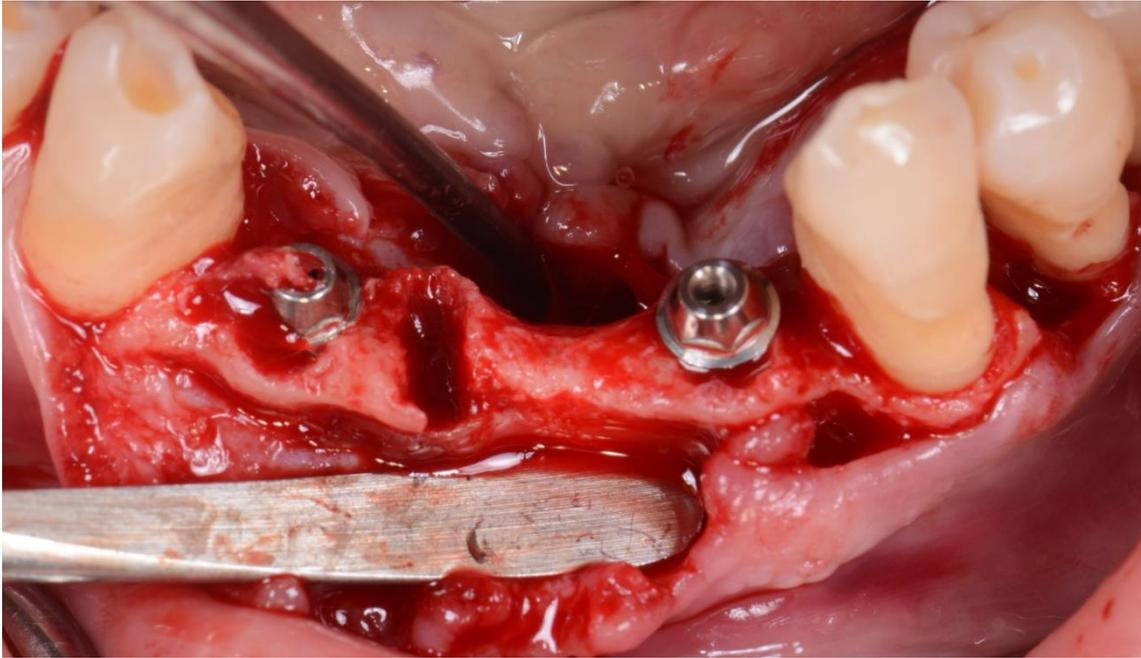

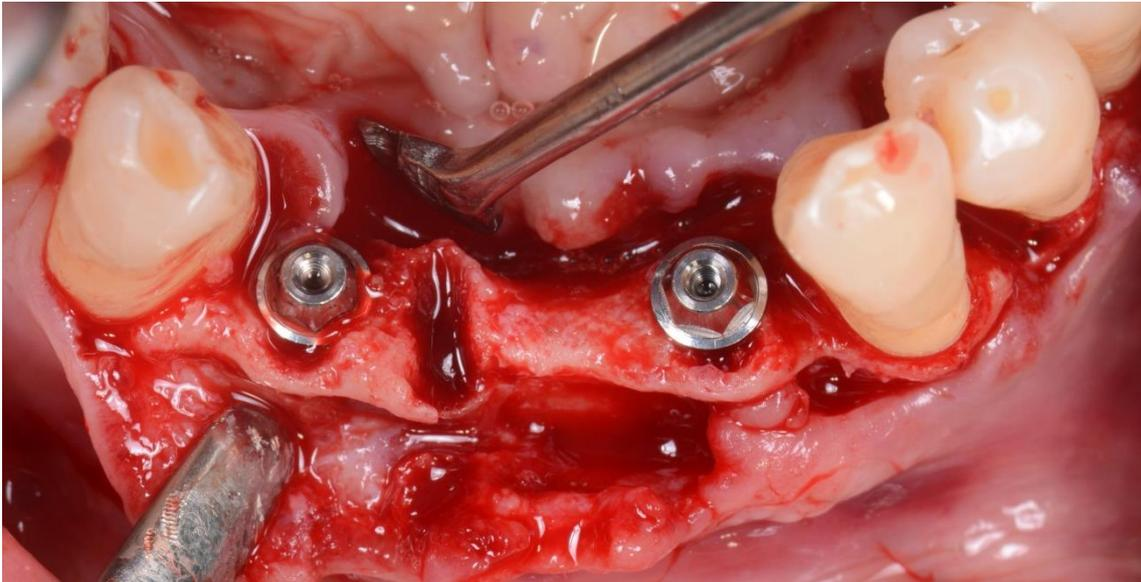

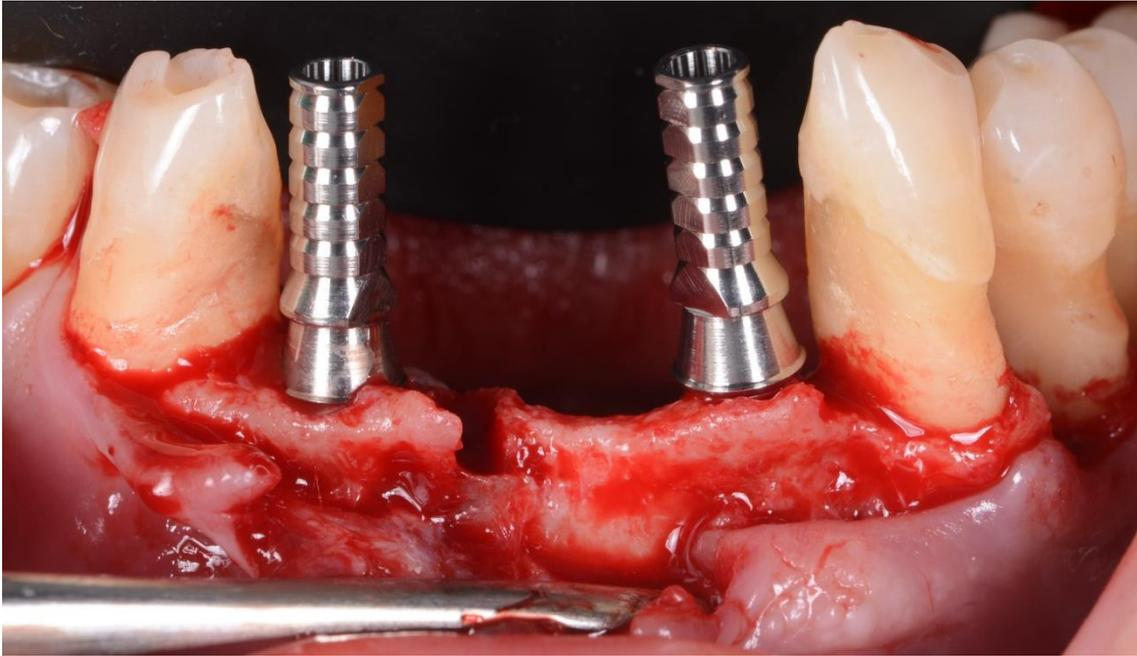

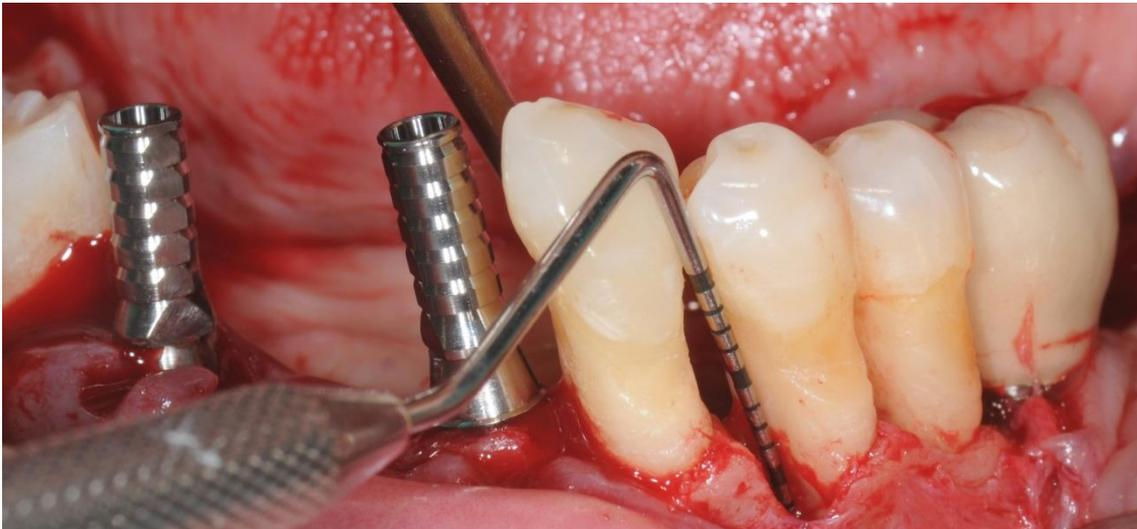

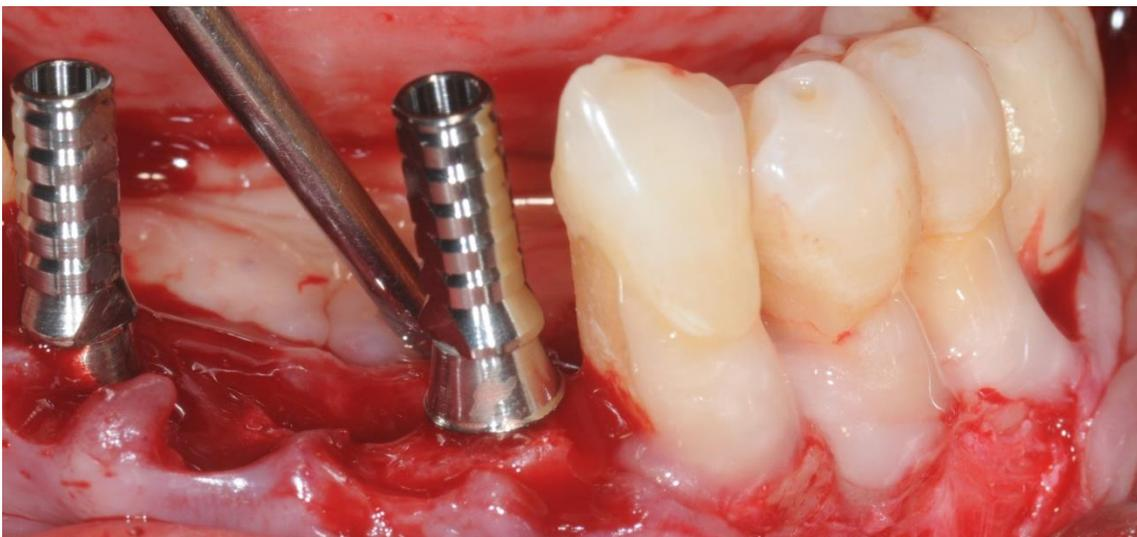

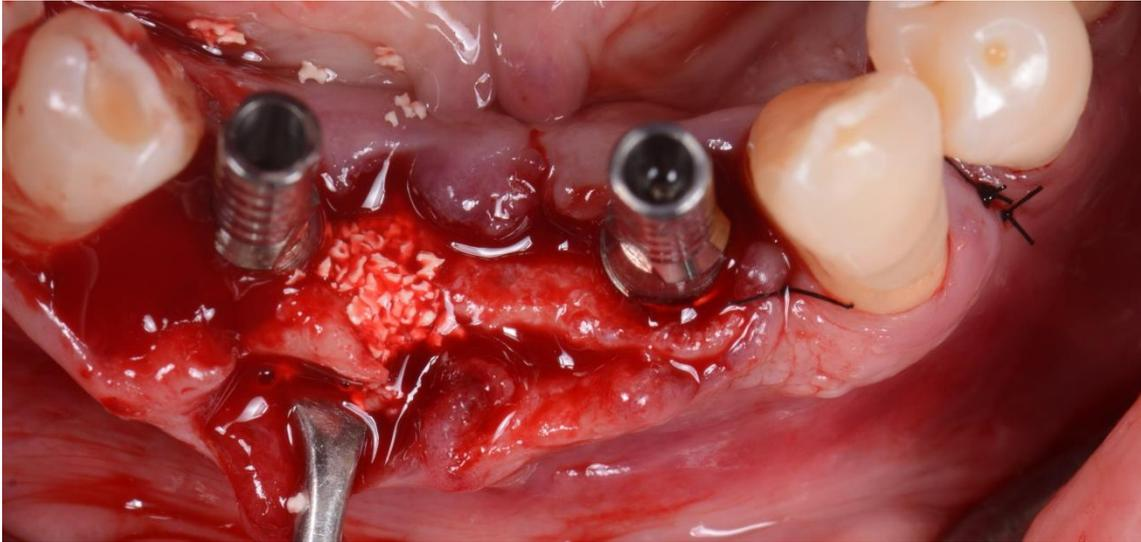

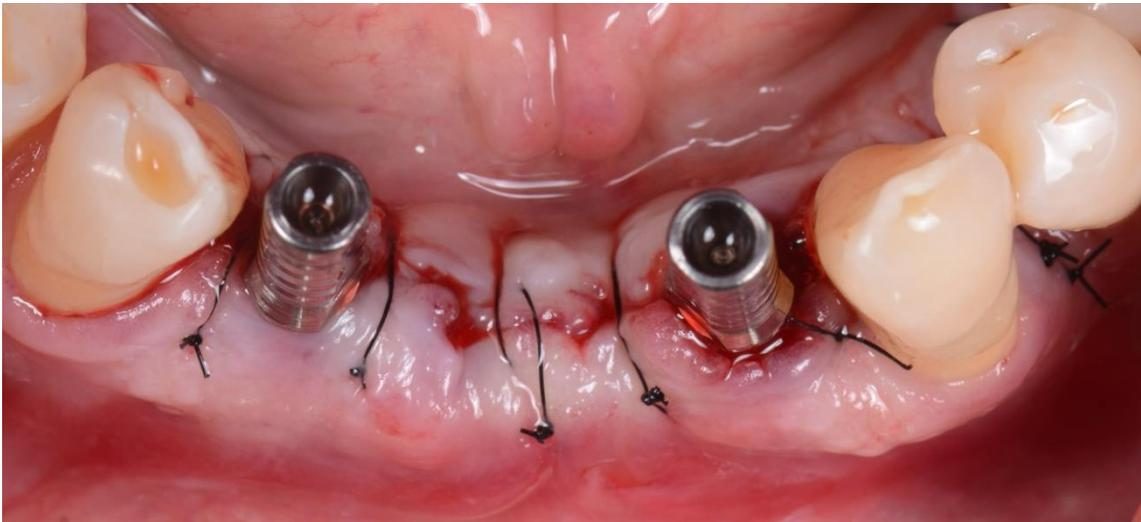

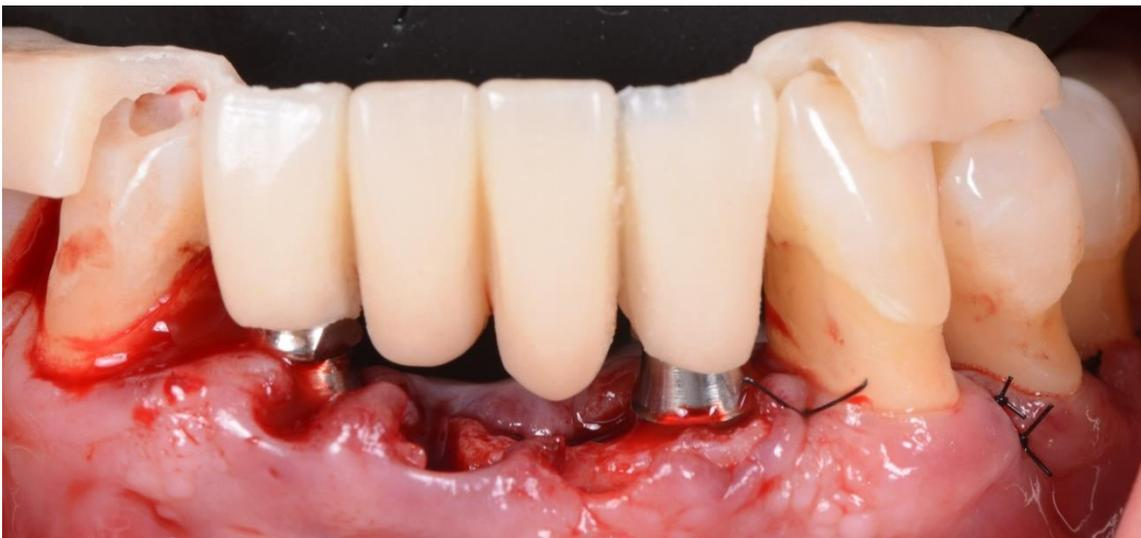

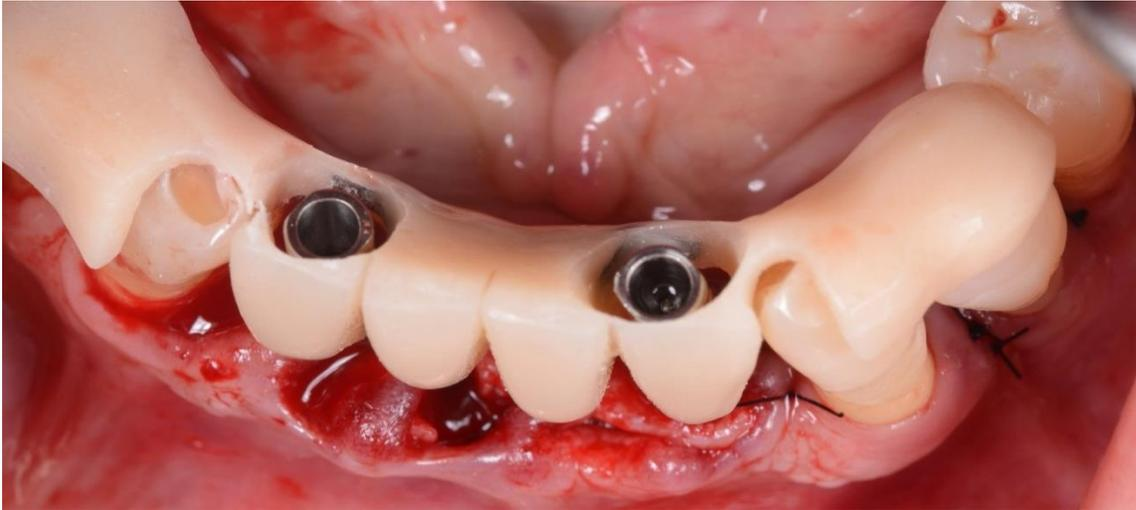

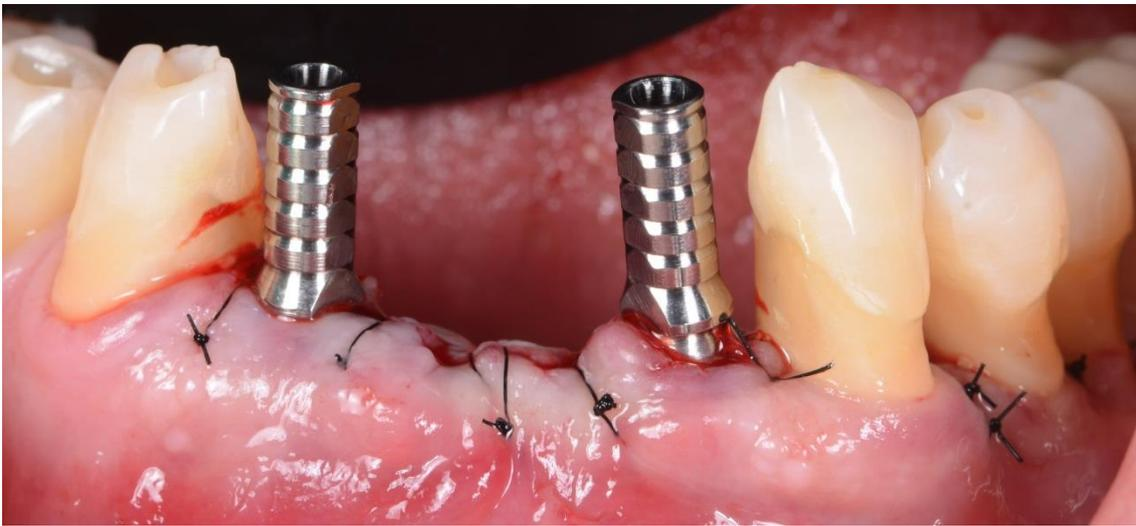

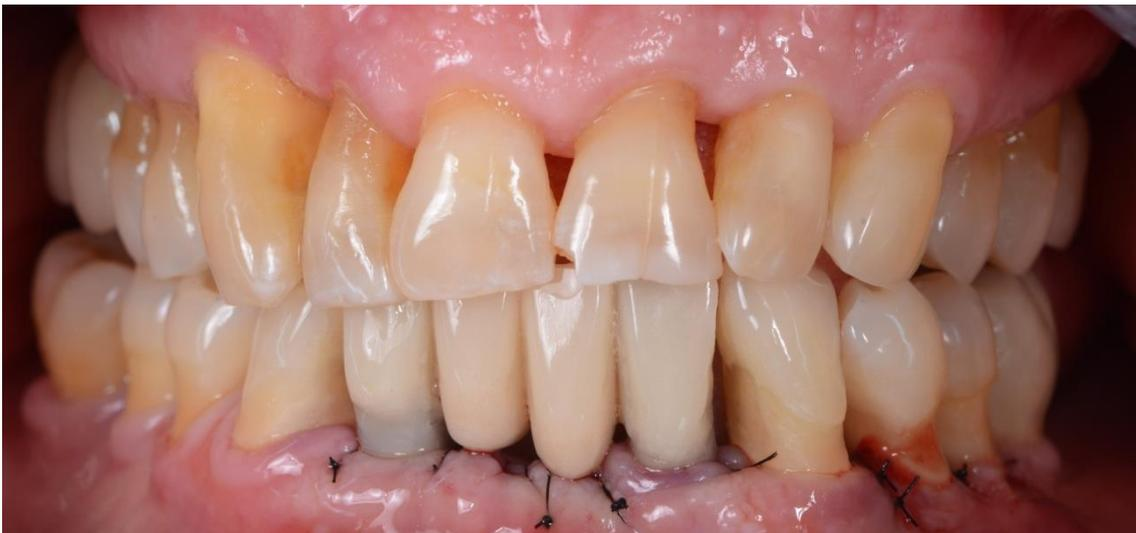

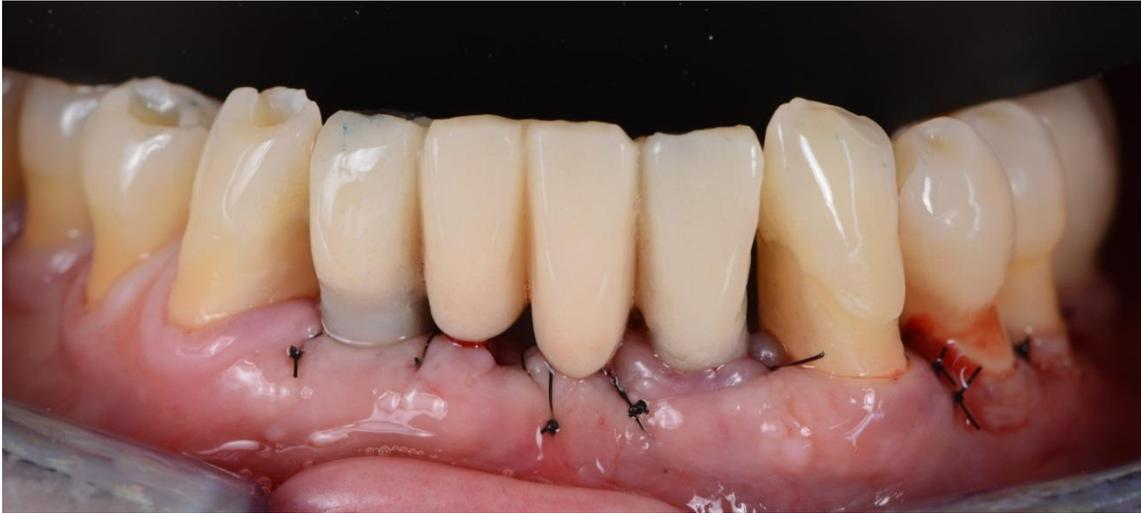

PERIAPICAL POSTQUIRURGICA



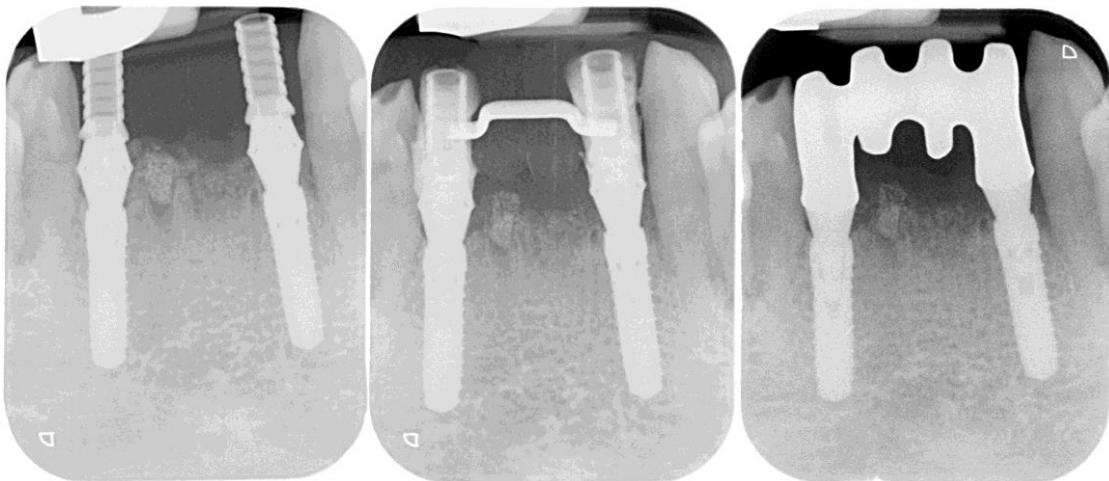

DOS SEMANAS DE CICATRIZACIÓN



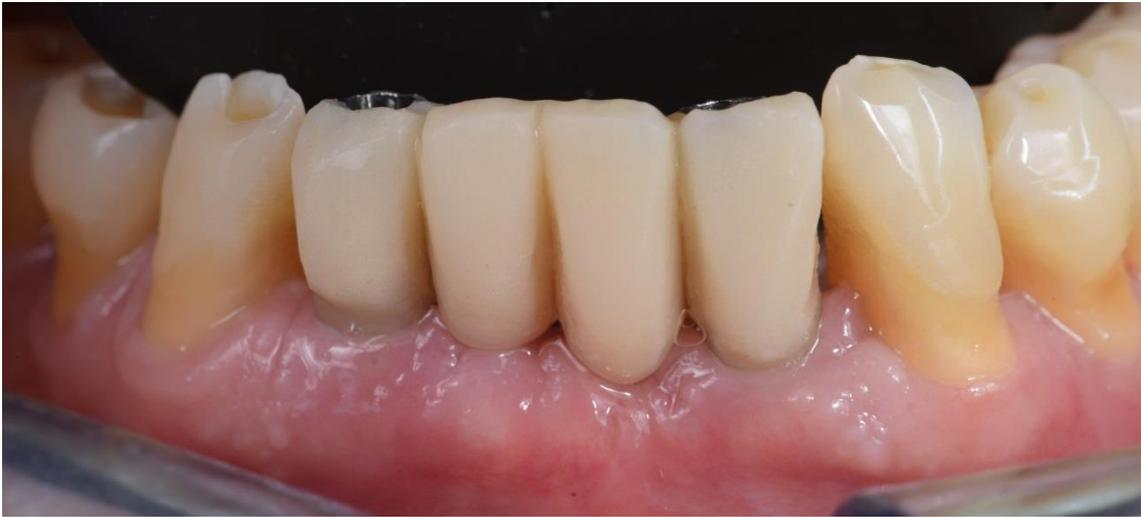

CUATRO SEMANAS DE CICATRIZACIÓN

